Effects of *Lacticaseibacillus paracasei* Shirota Supplementation on Growth Performance, Intestinal Health, and Fecal AFB<sub>1</sub> Metabolite in AFB<sub>1</sub>-Exposed Rats

(Kesan Pemberian Lacticaseibacillus paracasei Shirota terhadap Prestasi Pertumbuhan, Kesihatan Usus dan Metabolit AFB<sub>1</sub> di dalam Najis Tikus Terdedah AFB<sub>1</sub>)

Muhammad Firdhaus Shaharudin<sup>1</sup>, Siti Raihanah Shafie<sup>1</sup>, Maizaton Atmadini Abdullah<sup>2</sup>, Fauzah Abd Ghani<sup>2</sup>, Mohd Redzwan Sabran<sup>1,3</sup>\*

<sup>1</sup>Department of Nutrition, Faculty of Medicine and Health Science, Universiti Putra Malaysia, 43400 UPM Serdang, Selangor, Malaysia;

<sup>2</sup>Department of Pathology, Faculty of Medicine and Health Sciences, Universiti Putra Malaysia 43400 UPM Serdang, Selangor, Malaysia;

<sup>3</sup>Laboratory of Food Safety and Food Integrity, Institute of Tropical Agriculture and Food Security, Universiti Putra Malaysia, 43400, Serdang, Selangor, Malaysia.

\*Correspondence: mohdredzwan@upm.edu.my

#### Abstract

Aflatoxin  $B_1$  (AFB<sub>1</sub>) is a toxin produced by Aspergillus species of fungi. Findings in the literature has shown the potential of probiotic treatment to alleviate AFB<sub>1</sub> toxicity. This study explores the effects of Lacticaseibacillus paracasei Shirota (LcS) supplementation on the growth performance, intestinal health, and excretion of faecal AFB<sub>1</sub> metabolite of AFB<sub>1</sub>exposed rats. Thirty-two male Sprague Dawley rats were divided into control, AFB<sub>1</sub>, AFB1+LcS and LcS groups. AFB1 was given at a complete dosage of 25  $\mu$ g AFB1/kg body weight, while LcS supplementation at  $2 \times 10^9$  CFU/mL per day for four weeks. The average body weight of the AFB1 group showed no significant increase from week 2 to 4, while other groups had an increment throughout the study. The food intake of the  $AFB_1$  and  $AFB_1+LcS$ groups had significantly reduced throughout the treatment period. AFB<sub>1</sub> exposure caused several changes in the histomorphometry parameters but was normalised with LcS supplementation. The AFB<sub>1</sub> group showed mild to moderate inflammation in all intestinal parts, whereas only mild inflammation was observed in the jejunum and ileum of the  $AFB_1+LcS$ group. Faecal Bifidobacterium spp. counts showed an increment in three groups, while the  $AFB_1$  group showed a significant reduction. The faecal  $AFB_1$  in the  $AFB_1$  group was significantly lower than in the AFB<sub>1</sub>+LcS group. In conclusion, AFB<sub>1</sub> affected growth performance and intestinal health, and wherein the effects were alleviated by LcS supplementation. Further investigation on intestinal permeability and serum and urinary  $AFB_1$ level is suggested to understand the mechanism of probiotic- $AFB_1$  interaction in alleviating AFB<sub>1</sub> toxicity.

Keywords: Aflatoxin B<sub>1</sub>; Probiotics; Lacticaseibacillus paracasei Shirota; Intestinal health

### Abstrak

Aflatoksin  $B_1$  (AFB<sub>1</sub>) ialah toksin yang dihasilkan oleh spesies kulat Aspergillus. Penemuan dalam literatur telah menunjukkan potensi rawatan probiotik untuk mengurangkan ketoksikan AFB<sub>1</sub>. Kajian ini meneroka kesan pemberian Lacticaseibacillus paracasei Shirota (LcS) terhadap prestasi pertumbuhan, kesihatan usus, dan perkumuhan metabolit AFB<sub>1</sub> di dalam najis tikus yang terdedah kepada AFB<sub>1</sub>. Tiga puluh dua ekor tikus Sprague Dawley jantan dibahagikan kepada kumpulan kawalan, AFB<sub>1</sub>, AFB<sub>1</sub>+LcS dan LcS. AFB<sub>1</sub> diberikan pada dos lengkap 25 µg AFB<sub>1</sub>/kg berat badan, manakala pemberian LcS pada 2×10<sup>9</sup> CFU/mL sehari Jurnal Sains Kesihatan Malaysia 22 (2) 2024: 67-82 DOI : http://dx.doi.org/10.17576/JSKM-2024-2202-05

selama empat minggu. Purata berat badan kumpulan AFB<sub>1</sub> tidak menunjukkan peningkatan yang signifikan dari minggu 2 hingga 4, manakala kumpulan lain mengalami peningkatan sepanjang kajian. Selain itu, kumpulan AFB<sub>1</sub> dan AFB<sub>1</sub>+LcS mempunyai pengurangan pengambilan makanan yang signifikan sepanjang rawatan. Pendedahan AFB<sub>1</sub> menyebabkan beberapa perubahan dalam parameter histomorfometri tetapi telah dinormalisasi dengan pemberian LcS. Selain itu, semua bahagian usus kumpulan AFB<sub>1</sub> menunjukkan keradangan ringan hingga sederhana, manakala hanya keradangan ringan diperhatikan dalam jejunum dan ileum kumpulan AFB<sub>1</sub>+LcS. Kiraan Bifidobacterium spp. di dalam najis menunjukkan peningkatan dalam tiga kumpulan, sebaliknya kumpulan AFB<sub>1</sub> menunjukkan pengurangan yang signifikan. Tambahan pula, AFB<sub>1</sub> di dalam najis bagi kumpulan AFB<sub>1</sub> adalah jauh lebih rendah daripada kumpulan AFB<sub>1</sub>+LcS. Kesimpulannya, AFB<sub>1</sub> menjejaskan prestasi pertumbuhan dan kesihatan usus, di mana kesannya telah dikurangkan dengan pemberian LcS. Penyiasatan lanjut terhadap kebolehtelapan usus dan paras AFB<sub>1</sub> di dalam serum dan urin dicadangkan untuk memahami mekanisme interaksi probiotik-AFB<sub>1</sub> untuk mengurangkan ketoksikan AFB<sub>1</sub>.

Kata kunci: Aflatoxin B1; Probiotik; Lacticaseibacillus paracasei Shirota; Kesihatan usus

## INTRODUCTION

Aspergillus paraciticus and Aspergillus flavus are fungi that produce poisonous compounds named mycotoxins. Several mycotoxins such as aflatoxins, fumonisins, ochratoxin A, patulin. zearalenone. nivalenol/deoxynivalenol, trichothecenes and ergot alkaloids are known to affect human health and livestock (WHO 2018). The International Agency for Research on Cancer (IARC) has classified aflatoxin B1 (AFB<sub>1</sub>) as Group 1 carcinogens. Besides, AFB<sub>1</sub> is linked to the occurrence of liver humans (IARC 2002). cancer in Aflatoxicosis is a foodborne disease associated with aflatoxin exposure, known to affect the organs, especially the liver negatively. Fever, vomiting, and abdominal pain are among the common symptoms experienced by infected hosts (Kumar et al. 2017).

Previous studies have shown the  $AFB_1$ exposure effect of on the development of intestinal tumour-like growth (Liew et al. 2018; Nurul-Adilah et al. 2018) and changes in intestinal morphometry (Galarza-Seeber et al. 2016; Wang et al. 2018). Meanwhile, human AFB<sub>1</sub> exposure has been reported mostly in developing countries, where the screening and detection for fungus and the harvesting and storage practices of food commodities are not as strict as in the developed nations (CDC 2012). Several countries, such as northwest India in 1974, Malaysia in 1988, and Kenya in 1982, 2004 and 2005, had reported deaths due to the consumption of aflatoxin-contaminated foods (Lye et al. 1995; Abraham et al. 2012).

Probiotics are defined as "live microorganisms which, when administered in adequate amounts, confer a health benefit on the host" by the Food and Agriculture Organization of the United Nations/World Health Organization (FAO/WHO) (FAO/WHO 2001), have been reported to be able to alleviate the harmful effects of AFB<sub>1</sub> exposure. Probiotics can bind to AFB1 (Hernandez-Mendoza et al. 2009; Liew et al. 2018), reduce the level of AFB1 and its biomarkers in serum (Hernandez-Mendoza et al. 2009; Nikbakht Nasrabadi et al. 2013), and increase the excretion of AFB1 and its metabolites via urine (Huang et al. 2017; Liew et al. 2018; Nurul-Adilah et al. 2018) and faeces (Ahlberg et al. 2015). Other than that, the supplementation of probiotics can potentially restore gut microbiota, reverse intestinal dysbiosis and reduce the risk of developing liver cancer (Liew & Mohd-Redzwan 2018).

This study aims to determine the use of probiotic as a biological adsorbent of AFB<sub>1</sub> in alleviating AFB<sub>1</sub> toxicity effects. Indeed, the determination of faecal AFB<sub>1</sub> metabolites and faecal Lactobacillus spp., *Bifidobacterium* spp. and Lacticaseibacillus paracasei Shirota (LcS) profile would give deeper insight on the probiotic-aflatoxin role of complex formation in reducing the absorption of AFB<sub>1</sub>. Due to lack of conclusive evidence, explores the present study the histomorphometry of the small intestine and colon especially in AFB<sub>1</sub>-exposed rats, in which the histomorphometric data would reflect the integrity of the intestinal architecture. Finally, the rats' body weight and food consumption are assessed to demonstrate the toxicity effects of AFB1 effects on the intestinal absorption and appetite regulation, thereby enhance the comprehension on the health effects associated with AFB<sub>1</sub> exposure.

## MATERIALS AND METHODS

## Animal treatment protocol

The study protocol was approved by the Institutional Animal Care and Use Committee (IACUC) Universiti Putra Malaysia (UPM/IACUC/AUP-R083/2018). A total of 32 male Sprague Dawley rats (Alchemy Supplies Sdn. Bhd., Malaysia) aged from 7-8 weeks were divided equally (n = 8) into four groups; control, AFB<sub>1</sub>, AFB<sub>1</sub>+LcS, and LcS (Charan & Kantharia 2013; Nurul-Adilah et al. 2018). AFB<sub>1</sub> was given at a complete dosage of 25 µg AFB<sub>1</sub>/ kg body weight, equivalent to the amount of toxin commonly found in AFB<sub>1</sub>-contaminated food (Nurul-Adilah et al. 2018). The LcS was given to the rats at  $2 \times 10^9$  CFU/mL, the minimum concentration reported to remove 50 % aflatoxin significantly (Nikbakht Nasrabadi et al. 2013). After completing the 4-weeks treatment, all rats were injected mixture of Ketamine (75 mg/kg body weight) and Xylazine (5 mg/kg body weight) via intraperitoneal injection, euthanized, and blood and organs were collected. A 4-weeks intervention was chosen based on the methodology proposed by others (Nurul-Adilah et al. 2018, Liew et al. 2018) as the duration is capable of inducing aflatoxicosis. Food intake was calculated by subtracting the initial food given with the leftovers. The body weight of rats was taken weekly and analysed at four points of time, excluding the period of acclimatisation.

## Preparation of LcS culture

A probiotic drink containing LcS (purchased from a local store in Serdang, Selangor, Malaysia) was the source of live LcS bacteria. The 16s RNA bacterial sequence was analysed by the First BASE Laboratories Sdn. Bhd. (Seri Kembangan, Malaysia) to confirm the identity of the bacteria (Liew et al. 2022). One hundred microliters (100 µL) were taken from the probiotic drink and spread onto the De Man, Rogosa and Sharpe (MRS) agar (GranuCult<sup>TM</sup>, Sigma-Aldrich). The agar was incubated for 48 hours at 37 °C aerobically. Then, one colony of LcS was transferred into MRS broth and further incubated for 24 hours at 37°C in an incubator shaker at 250 rev/min. The growth of LcS was monitored optically every two hours at 600 nm.

The colony forming unit (CFU) was determined by transferring 100  $\mu$ L of the broth onto MRS agar and spreading it evenly. The CFU was calculated using the following formula:

CFU/mL =	Number of colonies ×Dilution factor	
	Volume plated	

The CFU/mL was used in expressing the CFU of LcS culture prepared for the supplementation, while CFU/g was used in expressing the CFU of the *Lactobacillus* spp., *Bifidobacterium* spp. and LcS counts in faecal samples. The LcS supplementation was given daily to the rats in ABB<sub>1</sub>+LcS and LcS groups at  $2\times10^9$  CFU/mL via oral gavage.

## Preparation of AFB<sub>1</sub> dosage

The AFB<sub>1</sub> (R-Biopharm, Darmstadt, Germany) stock was prepared by dissolving 25  $\mu$ g AFB<sub>1</sub> in 10 mL PBS solution. An approximately 0.9  $\mu$ g in 0.35 mL of AFB<sub>1</sub> was given daily for 4 weeks to each rat in the AFB<sub>1</sub> and AFB<sub>1</sub>+LcS groups (Oghenesuvwe et al. 2014; Pandy, 2020) via oral gavage to get a complete dosage of 25  $\mu$ g AFB1/kg of body weight.

## Samples collection

Pooled faecal samples were collected at two points: at baseline (Day 0) and the end of animal treatment (Day 28). Samples for bacteria culture were stored in 50 % (v/v) glycerol solution (Nikbakht Nasrabadi et al. 2013) and kept in the freezer at -80 °C until further analysis. Meanwhile, the samples for analysis of faecal AFB<sub>1</sub> were stored immediately at -80 °C after collection.

The small intestine and colon samples were collected and cut accordingly (Vdoviaková et al. 2016), and treated with 10 % formalin solution, for 3 days at room temperature (37 °C) (Nurul-Adilah et al. 2018). Histomorphometry of the duodenum, jejunum, ileum, and colon

The tissue samples in formalin solution were washed a few times with 80–95 % ethanol, followed by dehydration in absolute ethanol. Then, the samples were cleared using xylene and embedded in paraffin. Subsequently, the tissues were cut into sections of 4  $\mu$ m thickness. Lastly, the sections were stained with H&E for qualitative histological analysis (Nurul-Adilah et al. 2018).

The digital images of the samples were captured with a microscope equipped with a camera. Then, the images were analysed using ImageJ software (Wilson et al. 2018) for the villus height, villus width, crypt depth, surface area and villus height to crypt depth ratio (Galarza-Seeber et al. 2016).

Preparation of agar plates and faecal bacteria count

The MRS agar (GranuCult<sup>™</sup>, Sigma-Aldrich), Bifidobacterium agar (HiMedia Laboratories) and lactitol-LBSvancomycin (LLV) agar (Yuki et al. 1999) were used to determine Lactobacillus spp., Bifidobacterium spp. and LcS counts, respectively. The bacterial content in faecal samples was determined by standard bacteria culture (Cappucino & Sherman 2010). The pooled faecal samples were diluted in sterile peptone water using serial dilution method to a total of five dilutions for each sample. The bacteria culture was conducted using spread plate technique on three different selective agars as stated previously. Each sample was repeated in triplicate and expressed in CFU/g. Later, the values were transformed into log CFU/g for further statistical analysis.

## Determination of faecal AFB1

AFB<sub>1</sub> was extracted from faecal samples based on a previous study (Firmin et al.

2011) and with concentrated the immunoaffinity (IAC) column (R-RhÔne Ltd), Biopharm before the metabolite was analysed using an enzyme **RIDASCREEN®FAST** immunoassay, Aflatoxin (Art. No.: R5202, R-Biopharm, Darmstadt, Germany).

## Statistical analysis

Body weight, food intake, faecal Lactobacillus and faecal spp. *Bifidobacterium* spp. counts were determined by using one-way repeated measure ANOVA with post-hoc test (Tukey) and pairwise comparison test, whereas the morphometric data were analysed using one-way ANOVA. The comparison between faecal AFB<sub>1</sub> and LcS counts were determined using an independent sample t-test. All data were expressed as means and standard deviation (mean  $\pm$  SD), and significance was assessed with p < 0.05. The histological analysis for inflammation and tumour-like growth were reported as descriptive results. Statistical analysis was conducted using IBM SPSS Statistics software (Version 26).

## RESULT AND DISCUSSION

# Changes in rats' body weight

The difference in body weight can be observed when comparing the AFB<sub>1</sub> group with other groups. Although there were no significant differences (p > 0.05) between the groups in week 3 and week 4, a slower increment of body weight was observed in the AFB<sub>1</sub> group compared to others. In addition, there was no significant increase (p > 0.05) in body weight from week 2 to week 4 within the AFB<sub>1</sub> group. Some rats in the AFB<sub>1</sub> group experienced weight loss during weeks 2, 3, and 4 of the trial, which significantly reduced the average weight growth of the rats in that group (Figure 1).

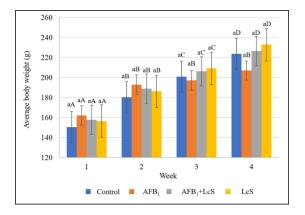

Figure 1 The average body weight of rats in four groups (n = 8). Values with different lowercase superscript (a) indicate significant different (p < 0.05) between groups at the same time period. Values with different uppercase superscript (A, B, C, D) indicate significant different (p < 0.05) within each group across different time periods from baseline to end. End. Error bars indicate standard deviation.

The AFB<sub>1</sub> exposure impacted the body weight of the rats in the present study, but the average body weight did not significantly decrease, in contrast to earlier studies (Liew et al. 2018; Nurul-Adilah et al. 2018: Nikbakht Nasrabadi et al. 2013). It is clear from the literature that rats exposed to AFB<sub>1</sub> gained much less body weight than those in the control groups, whether fed a normal diet (Liew et al. 2018; Nikbakht Nasrabadi et al. 2013) or a highprotein diet (Nurul-Adilah et al. 2018). This can be due to impaired digestive enzyme activities, which result in the malabsorption of nutrients (Liew et al. 2018) and the change in the metabolic processes such as tricarboxylic acid (TCA) cycle, glucose, and fatty acid synthesis. The supplementation of LcS (Liew et al. 2018; Nurul-Adilah et al. 2018; Nikbakht Nasrabadi et al. 2013) and other probiotics (El-Nezami et al. 2000) in rats exposed with AFB<sub>1</sub>, as in the AFB<sub>1</sub>+LcS group of the present study showed a substantial weight gain, similar to the trend observed in the control and LcS groups. This is due to the binding capacity of probiotics towards AFB<sub>1</sub> (Liew et al. 2018; Hernandez-Mendoza et al. 2009; Nikbakht Nasrabadi et al. 2013; Awad et al. 2009) which can reduce AFB<sub>1</sub> absorption and damage towards the intestine (Awad et al. 2009),

subsequently mitigate the adverse effects of AFB<sub>1</sub> toxicity on gut health.

The effects of AFB<sub>1</sub>-exposure and LcS supplementation on food intake

The AFB<sub>1</sub> group showed a significant reduction (p < 0.05) in average food intake significant throughout the study. A reduction (p < 0.05) was also observed in the AFB<sub>1</sub>+LcS group from Week 1 to Week 3. However, there was a significant increase (p < 0.05) in food intake of this group from Week 3 to Week 4, unlike the AFB<sub>1</sub> group which remains to decrease until the end of the study. Other than that, the LcS group had a significant increase (p < 0.05) in food intake throughout the study, and only the control group showed no significant changes over the 4-week period (Figure 2).

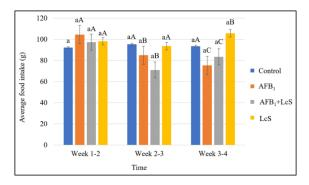

Figure 2 The average food intake of rats for each group (n = 8). Values with different lowercase superscript (a) indicate significant different (p < 0.05) between groups at the same time period. Values with different uppercase superscript (A, B, C) indicate significant different (p < 0.05) within each group across different time periods from baseline to end. End. Error bars indicate standard deviation.

AFB<sub>1</sub> was associated with its neurodegenerative effect, affecting the expressions of neuropeptide EM66 and its precursors, SgII, which plays an important role in regulating appetite in rats exposed repeatedly to  $AFB_1$  (Trebak et al. 2015). Besides, the binding of AFB1 towards DNA and RNA produces aflatoxin  $B2\alpha$ , a compound that can reduce enzyme activity required for digestion and absorption by reacting to amino groups of functional protein (Pandey & Chauhan 2007). This may explain the reduced body weight and food intake of AFB<sub>1</sub>-exposed rats. Similar to previous findings, AFB1 ingestion reduced food intake in chicken (Pandey & Chauhan 2007) and pigs (Rustemeyer et al. 2010). Other hormones that might be affected by AFB<sub>1</sub> exposure are leptin, insulin, adiponectin, resistin, nesfatin-1, adropin, omentin-1, GLP-1, GLP-2 and glucagon (Cabral et al. 2020), even though the findings in existing literature are inconclusive. As reported previously, the binding capacity of LcS towards AFB<sub>1</sub> was able to reduce the AFB<sub>1</sub> absorption, thus preventing any intestinal damage (Awad et al. 2009), toxin translocation (Schoultz & Keita 2020), nutrients malabsorption and metabolism (Nikbakht Nasrabadi et al. 2013), as well as the alteration of hormones, enzymes or neuropeptides production related to appetite, digestion and absorption (Cabral et al. 2020; Trebak et al. 2015; Pandey & Chauhan 2007). Indeed, these were reflected in a higher average food intake in the LcS and AFB<sub>1</sub>+LcS groups in comparison with the  $AFB_1$  group, as observed in the present study.

Morphometric analysis of the duodenum, jejunum, and ileum

As shown in Table 1, the villus heights of the duodenum and ileum of the AFB1 group were significantly reduced (p < 0.05) compared to the control group. Meanwhile, the AFB<sub>1</sub>+LcS group showed improvement in villus height measurements in the duodenum compared to the AFB<sub>1</sub> group. The villus height of the ileum of the AFB<sub>1</sub>+LcS group was slightly higher than that of the AFB<sub>1</sub> group, however, there was no significant difference (p > 0.05) between the two groups. The crypt depth of the AFB<sub>1</sub> group was also lower at the duodenum compared to AFB<sub>1</sub>+LcS. The ileal crypt depth of the AFB<sub>1</sub> group was significantly lower (p < 0.05)in comparison to the AFB<sub>1</sub>+LcS group. However, there were no significant differences (p > 0.05) in villus height and crypt depth in the jejunum of rats in all groups.

The villus width and surface area of the duodenum did not show any significant changes (p > 0.05) with exposure to AFB<sub>1</sub> and supplementation of LcS compared to the control group. Besides, the villus width of the jejunum in the AFB<sub>1</sub> group was significantly higher (p < 0.05), leading to a much bigger surface area than the control group. In the ileum, no significant differences (p > 0.05) were found between all groups. However, the surface areas of the AFB<sub>1</sub> and AFB<sub>1</sub>+LcS groups were smaller, as the villus height of these groups were significantly reduced (p < 0.05)compared to the control and LcS groups. The significant increase (p < 0.05) in villus width observed in the jejunum of the  $AFB_1$ group might be contributed by the accumulation of inflammatory cells in the villi.

studies Previous showed inconclusive findings on the morphometric measurements in relation to aflatoxin exposure (Galarza-Seeber et al. 2016). There were no significant changes in villus height of AFB<sub>1</sub>-exposed broiler chickens, while a significant reduction in the villus width and crypt depth was reported with probiotic yeast supplementation (Povolini et al. 2019). Other studies reported a decrease in villi height of jejunum with aflatoxin exposure compared to the control group of broiler chicks (Jahanian et al. 2016) and an increase in villus height with AFB<sub>1</sub> exposure (Applegate et al. 2009; Zhang et al., 2014). However, the literature also suggests that supplementing probiotics in animal models is known to improve intestinal morphology. There was а significant increase in villus height, crypt depth and villus width in the duodenum, ileum and cecum (Galosi et al. 2021), a significantly higher villus height, width and surface area in duodenum and jejunum of one-day-old chicken (Sobolewska et al. 2017), and a significant increase in villus

### Jurnal Sains Kesihatan Malaysia 22 (2) 2024: 67-82 DOI : http://dx.doi.org/10.17576/JSKM-2024-2202-05

## Table 1 Histomorphometric data of duodenum, jejunum, and ileum (n = 8)

	Mean ± SD					
	Villus height (µm)	Crypt depth (µm)	Villus width (μm)	Surface area (mm <sup>2</sup> )	VH:CD ratio	
Duodenum						
Control	$267.95 \pm 27.16^{\rm a}$	$104.93 \pm 10.16^{\rm a}$	$74.21 \pm 4.54^{a}$	$62.46\pm7.34^{\rm a}$	$2.58\pm0.39^{\rm a}$	
AFB <sub>1</sub>	$208.64 \pm 23.18^{b}$	$80.69\pm10.28^{\mathrm{b}}$	$79.79 \pm 11.84^{\rm a}$	$52.74 \pm 12.62^{a}$	$2.62\pm0.45^{ab}$	
AFB1+LcS	$246.33 \pm 26.73^{\rm a}$	$94.32\pm16.52^{ab}$	$72.30\pm14.00^{\rm a}$	$56.16\pm13.64^{\mathrm{a}}$	$2.70\pm0.60^{ab}$	
LcS	$250.31 \pm 15.81^{\rm a}$	$79.48\pm7.58^{b}$	$67.11 \pm 21.79^{a}$	$53.40\pm20.40^{a}$	$3.17\pm0.33^{\rm b}$	
Jejunum						
Control	$203.33\pm9.68^a$	$79.38\pm8.35^{\mathrm{a}}$	$67.69\pm10.02^{\rm a}$	$43.19\pm6.67^{\rm a}$	$2.59\pm0.30^{\rm a}$	
AFB1	$200.33 \pm 14.71^{\rm a}$	$80.99\pm5.99^{\mathrm{a}}$	$80.40\pm9.67^{b}$	$50.88\pm9.25^{\rm a}$	$2.49\pm0.26^{\rm a}$	
AFB1+LcS	$190.52 \pm 7.78^{\rm a}$	$78.43 \pm 11.61^{\mathrm{a}}$	$69.58\pm6.44^{ab}$	$41.61\pm3.68^{\rm a}$	$2.48\pm0.42^{\rm a}$	
LeS	$188.66\pm16.50^{\mathrm{a}}$	$75.04\pm10.47^{\rm a}$	$67.26\pm11.18^{\text{a}}$	$40.24\pm9.35^{b}$	$2.58\pm0.55^{\rm a}$	
Ileum						
Control	$264.67\pm49.02^{\mathtt{a}}$	$99.58\pm14.78^{\text{ac}}$	$73.52\pm13.26^{\text{a}}$	$61.28\pm18.33^{ab}$	$2.74\pm0.82^{ab}$	
AFB <sub>1</sub>	$203.16 \pm 15.43^{b}$	$82.22\pm13.99^{\rm d}$	$73.26\pm9.61^{\mathrm{a}}$	$46.83 \pm 5.45^{\text{b}}$	$2.54\pm0.52^{\rm ac}$	
AFB1+LcS	$209.10 \pm 32.19^{b}$	$112.81 \pm 8.77^{ab}$	$75.54\pm10.53^{\rm a}$	$49.64\pm10.35^{ab}$	$1.88\pm0.40^{\rm c}$	
LcS	$265.54 \pm 14.84^{\rm a}$	$93.53\pm6.92^{\circ}$	$78.07\pm13.70^{\mathrm{a}}$	$65.20 \pm 12.51^{a}$	$2.86\pm0.32^{ab}$	

The values with different superscript letters (a, b, c, d) indicate significant different (p < 0.05). VH:CD ratio is the ratio between villus height and crypt depth of the same sample.

height and villus height to crypt depth ratio, while the crypt depth measurement in the ileum was significant reduced (Awad et al. 2008). The contradicted findings from others and this study might be due to some notable differences in the treatment protocol conducted. The study by Galosi et al. (2021) uses a multi-strain probiotic supplement at  $2 \times 10^{11}$  CFU/L, while Sobolewska et al. (2017) uses synbiotic, a mixture of probiotic and prebiotic in oneday old chicken. Despite the findings of this study contradicting some literature probiotic suggesting that treatment enhances intestinal morphology, it is evident that LcS supplementation in AFB<sub>1</sub>exposed rats alleviates morphological damage to the intestine, albeit without necessarily improving its morphology compared to the control group. Hence, to enhance intestinal morphology through probiotic supplementation in the future, researchers should consider various factors such as dosage, animal's developmental phase or age, and the combination of probiotics or prebiotics utilised.

A healthy small intestine is essential for proper physiology, including nutrient absorption, immune function, and gut microbiota balance. The epithelial barrier, comprised which is of epithelial intercellular junctions, would be altered by alterations in intestinal morphometry. This important structure is responsible for maintaining the intestinal permeability and integrity intact (Bhat et al. 2019; Ducatelle et al. 2018). The atrophy of intestinal structure, especially the villus, would affect the absorptive capability of the intestine (Feng et al. 2017), as it will influence the surface for absorption, the overall nutrients transport system and the expression of the enzyme on the brush border membrane (Awad et al. 2009). In this study, the improvement observed in the AFB1+LcS group compared to the AFB<sub>1</sub> group in term of villus height and crypt depth in the duodenum and ileum, underscore the beneficial effects of LcS supplementation

in mitigating AFB<sub>1</sub> exposure, and capable of maintaining the proper intestinal physiology.

Presence of inflammation in the duodenum, ileum, and colon of AFB<sub>1</sub>-exposed rats

In contrast to the control group, the  $AFB_1$ group displayed signs of inflammation in all parts of the intestine [Figure 3(A) - (C)] and colon [Figure 3 (D)]. In particular, the samples [Figure 3 jejunum (B)] inflammation demonstrated moderate characterised by dense, highly accumulated pink lymphocyte stains. On the other hand, only mild inflammation was observed in the jejunum and ileum of the AFB<sub>1</sub>+LcS group. This observation may indicate the antiinflammatory activity of LcS against AFB1 on the intestine. The control and LcS groups showed no sign of inflammation in all parts of the intestines observed. Previous studies have reported similar findings on the accumulation of inflammatory cells (Povolini et al. 2019; Jin et al. 2021), as well as the occurrence of congested blood vessels (Akinrinde et al. 2019) and oedema (Povolini et al. 2019) in small intestines of AFB<sub>1</sub>-exposed animals. An increase in proinflammatory biomarkers such as toll-like receptor 4 (TLR4), nuclear factor kappalight-chain-enhancer of activated B cells  $(NF-\kappa B)$ , tumour necrosis factor-alpha (TNF-α), interleukin-6 (IL-6), thioredoxininteracting protein (TXNIP), nucleotidebinding domain-like receptor protein 3 (NLRP3), and interleukin-18 (IL-18) were reported in AFB<sub>1</sub>-exposed ducks (Jin et al. 2021).

Elevated production of proinflammatory cytokines and the release of free radicals resulting from  $AFB_1$  exposure are expected to induce oxidative stress, potentially compromising the proper physiological functions of the immune system over time (Jin et al. 2021; Dey et al. 2021). The NF- $\kappa$ B signalling pathway is

#### Jurnal Sains Kesihatan Malaysia 22 (2) 2024: 67-82 DOI : http://dx.doi.org/10.17576/JSKM-2024-2202-05

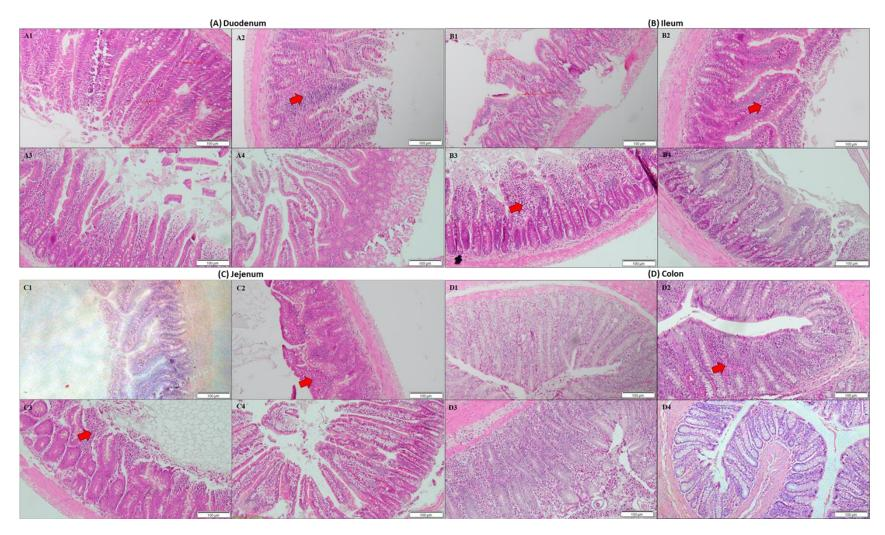

Figure 3. H&E staining of the duodenum (A), jejunum (B), ileum (C) and colon (D). 1: Control group, 2: AFB<sub>1</sub> group, 3: AFB<sub>1</sub>+LcS group, 4: LcS group. The arrow indicates inflammation. In the duodenum, mild lymphocyte accumulation (inflammation) was observed in the AFB<sub>1</sub> group, and no inflammation was found in other groups. In the jejunum and ileum, moderate lymphocyte accumulation (inflammation) was observed in the AFB<sub>1</sub> group, while the AFB<sub>1</sub>+LcS group showed mild accumulation. The control and LcS groups did not show any inflammation. In the colon, moderate lymphocyte accumulation (inflammation) was observed in the AFB<sub>1</sub> group. There was no inflammation found in other groups.

one of the inflammatory signalling pathways activated by AFB<sub>1</sub>-induced oxidative stress (Jin et al. 2021), triggering the production of primarily TNF- $\alpha$  and interleukin-1 (IL-1) that are associated with irritable bowel diseases (IBD), rheumatoid arthritis, chronic obstructive pulmonary disease (COPD) and asthma (Lawrence 2009).

Absence of tumour-like growth in the duodenum, jejunum, ileum and colon in AFB<sub>1</sub>-exposed rats

There was no tumour-like growth observed in AFB<sub>1</sub>-exposed rats in the present study. This finding contradicts the previous study (Nurul-Adilah et al., 2018), which reported the presence of carcinoma in both the small intestine and colon. Only a few studies have reported AFB<sub>1</sub> toxicity and tumour growth in intestinal tissue, particularly the small intestine. There were reports on AFB<sub>1</sub> exposure on the progression of colorectal cancer (Carvajal-Moreno 2017; Cullen et al. 1987), which were dose-dependent (Cullen et al. 1987), tumour progression in the colon (Ibrahim 2013), and the occurrence of intestinal adenocarcinoma, but none were observed in the lower dosage of AFB<sub>1</sub> (Cullen et al. 1987).

Changes in *Lactobacillus* spp. and *Bifidobacterium* spp. faecal count on selective agar media

There were significant increases (p < 0.05) in faecal *Lactobacillus* spp. count from baseline to the end for the control and LcS groups, while there were no significant differences (p > 0.05) in the other two groups. On the other hand, there was a significant reduction (p < 0.05) in *Bifidobacterium* spp. count in the AFB<sub>1</sub> groups compared to the other groups (Figure 4).

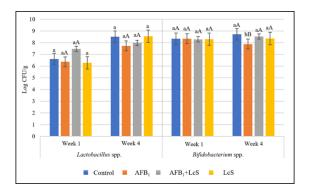

Figure 4 The comparison of rats' faecal *Lactobacillus* spp. and *Bifidobacterium* spp. counts. Values with different lowercase superscript (a, b) indicate significant different (p < 0.05) between groups at the same time period. Values with different uppercase superscript (A, B) indicate significant different (p < 0.05) within each group across different time periods from baseline to end. Time period; 1) Week 1: Baseline, and 2) Week 4: End. Error bars indicate standard deviations.

The presence of mycotoxin within the gut can disrupt the gut microbiota by diminishing beneficial bacteria and increasing harmful strains (Liew & Mohd-Redzwan 2018; Wang et al. 2015). Interestingly, in this study, there were no significant changes in faecal Lactobacillus spp. of AFB<sub>1</sub>-exposed rats, while there was a significant reduction in *Bifidobacterium* spp. count in the  $AFB_1$  groups. These findings align with the previous study, suggesting a dose-dependent relationship (He et al. 2018). The significant reduction of Bifidobacterium spp. counts in AFB1exposed rats might suggest either caused by its direct impact on intestinal dysbiosis (Ducatelle et al. 2018) or by the changes in serum cortisol levels due to stress (Aizawa 2019) associated with  $AFB_1$ et al. exposure.

Presence of AFB<sub>1</sub> and LcS in faeces of AFB<sub>1</sub>-exposed rats

Faecal samples of the AFB<sub>1</sub>+LcS group were found to have significantly higher (p < 0.05) AFB<sub>1</sub> concentration compared to the AFB<sub>1</sub> group (Table 2), and the AFB<sub>1</sub>+LcS group had significantly higher (p < 0.05) LcS recovered on LLV agar compared to the LcS group (Table 3).

Table 2FaecalAFB1metaboliteinAFB1+LcSandAFB1groups

Groups	Mean ± SD (log CFU/g)	<i>t</i> -value	<i>p</i> -value
AFB <sub>1</sub> + LcS	$8.75\pm0.05$	5.092	0.007
LcS	$7.79 \pm 0.32$		

The independent sample t-test of pooled samples of 8 rats per group for the AFB<sub>1</sub>+LcS and AFB<sub>1</sub> group. Triplicate analysis was conducted from pooled samples of each group. The means and standard deviations (SD) indicate the measurement of faecal AFB<sub>1</sub>. Means are significantly different at p < 0.05.

Table 3 LcS recovered from faecal samples of rats in AFB<sub>1</sub>+LcS and LcS groups on LLV Agar

Groups	Mean ± SD (µg/L)	<i>t</i> -value	<i>p</i> -value
AFB1+ LcS	$45.48\pm0.23$	77.319	0.000
AFB <sub>1</sub>	32.21 ± 0.19		

The independent sample t-test of pooled samples of 8 rats per group for the AFB<sub>1</sub>+LcS and AFB<sub>1</sub> group. Triplicate analysis was conducted from pooled samples of each group. The means and standard deviations (SD) indicate the measurement of faecal LcS count. Means are significantly different at p < 0.05.

Previous studies have reported significantly higher serum AFB<sub>1</sub> in AFB<sub>1</sub>induced rats as compared to those supplemented with LcS (Liew et al. 2018; Nikbakht Nasrabadi et al. 2013), which indicates a higher absorption of AFB1 in the absence of probiotics. The formation of a probiotic-aflatoxin complex in the gut, which is subsequently excreted together in faeces illustrates the interaction between bacteria and aflatoxin (Ahlberg et al. 2015). The detection of AFB<sub>1</sub> and its metabolites in faecal and urine samples of AFB<sub>1</sub>exposed animals indicates the level of unabsorbed AFB<sub>1</sub> (Gratz et al. 2006). AFB<sub>1</sub> metabolites such as AFM1 (Nikbakht Nasrabadi et al. 2013) and AFB-N<sup>7</sup>guanine (Huang et al. 2017) were also reduced in the presence of probiotic supplementation. In this study, the higher concentration of AFB<sub>1</sub> and LcS counts recovered from faecal

samples in the  $AFB_1+LcS$  group compared to the  $AFB_1$  group suggests an enhanced excretion of  $AFB_1$  via faecal route, facilitated by the formation of a probioticaflatoxin complex. As a result, intestinal histomorphometry is preserved against damage caused by  $AFB_1$ , ensuring its proper functioning.

The probiotic-aflatoxin complex formation mainly depends on the probiotics' binding efficiency. The viable LcS, cell wall fragments and heat-treated LcS were reported to have 98, 97 and 81 % binding efficiency towards AFB<sub>1</sub> in vitro (Liew et al. Furthermore, eight 2018). different Lactobacillus casei strains were tested, and the percentage of AFB<sub>1</sub> bound was from 10 to 50 % (Hernandez-Mendoza et al. 2009). In another study, Lactobacillus rhamnosus GG, Lactobacillus rhamnosus LC-705 and Propionibacterium freudenreichii spp. shermanii JS reduced AFB1 absorption in chicken duodenum at one-minute exposure, with 70, 37 and 63 % efficiency, respectively (El-Nezami et al. 2000). In previous studies, probiotics have been employed as supplements due to their ability to bind aflatoxin, aiming to alleviate the detrimental effects of AFB<sub>1</sub> exposure. This study delves deeper into the binding efficiency of LcS, elucidating it through LcS counts recovered from faecal samples. Moreover, the AFB<sub>1</sub>+LcS group exhibited higher faecal  $AFB_1$ concentration compared to the LcS group, further underscoring this binding mechanism.

### CONCLUSION

The present study shows that with LcS supplementation, the harmful effects of AFB<sub>1</sub> exposure can be alleviated to a degree that is almost similar to the non-exposed rats. The AFB<sub>1</sub>+LcS group shows an increase in average body weight throughout the study, while the average food intake showed a significant increase at Week 3 to Week 4, a rebound after experiencing a significant reduction from Week 1 to Week

2 in comparison to the AFB<sub>1</sub> only group. Other than that, the H&E staining of the small intestine and colon only shows a mild inflammation with to no LcS supplementation, whereas a mild to moderate inflammation in the absence of probiotic supplementation. any The histomorphometry of small intestine also shows no significant differences in almost all measurements in the duodenum, jejunum and ileum of the AFB<sub>1</sub>+LcS group in comparison to the control group, which indicates the role of LcS in maintaining the integrity of the small intestine. The findings on the increased levels of faecal AFB<sub>1</sub> concentration and elevated counts of faecal LcS in the AFB<sub>1</sub>+LcS group provides explanation and reinforcement for the proposed mechanism of AFB1-LcS binding in the intestine and its subsequent excretion faecal route. For via a deeper of how LcS comprehension supplementation influences AFB1 excretion, further investigation into aspects such as intestinal permeability, serum and urinary AFB<sub>1</sub> levels. and similar factors is warranted.

## ACKNOWLEDGMENT

A gratitude to the staff and postgraduate students of the Faculty of Medicine and Health Sciences, Universiti Putra Malaysia, who helped with the research. The researchers also would like to thank the Ministry of Higher Education Malaysia for financial the support under the Fundamental Research Grant Scheme (FRGS/1/2018/SKK06/UPM/02/2). This manuscript is a part of a Master Science thesis by Muhammad Firdhaus Shaharudin submitted to Universiti Putra Malaysia.

# REFERENCES

Abraham, A., Al-Khaldi, S., Assimon, S. A. Beaudry, C., Benner, R. A., Bennet, R., Binet, R., Cahill, S. M., Burkhardt, W., Chen, Y., Day, J., Deeds, J., DeGrasse, S., DePaola, A., Feng, P., Foley, S., Fry Jr., F. S., Granade, H. R., Hait, J., ... Ziobro, G. 2012. Bad Bug Book, Handbook of Foodborne Pathogenic Microorganisms, and Natural Toxins. (K. Lampel, S. Al-Khaldi, & S. M. Cahill, Eds.) (2nd Ed.). Center for Food Safety and Applied Nutrition, of the Food and Drug Administration (FDA). FDA.

- Ahlberg, S. H., Joutsjoki, V., & Korhonen, H. J. 2015. Potential of lactic acid bacteria in aflatoxin risk mitigation. International Journal of Food Microbiology, 207, 87– 102. doi: 10.1016/j.ijfoodmicro.2015.04.042
- Aizawa, E., Tsuji, H., Asahara, T., Takahashi, T., Teraishi, T., Yoshida, S., Koga, N., Hattori, K., Ota, M., & Kunugi, H. 2019. Bifidobacterium and Lactobacillus counts in the gut microbiota of patients with bipolar disorder and healthy Frontiers in Psychiatry, controls. 10(JAN), 1 - 8. doi: 10.3389/fpsyt.2018.00730
- Akinrinde, A. S., Adebiyi, O. E., & Asekun, A. 2019. Amelioration of Aflatoxin B1-induced gastrointestinal injuries by Eucalyptus oil in rats. Journal of Complementary and Integrative Medicine, 17(1), 1–11. doi: 10.1515/jcim-2019-0002
- Applegate, T. J., Schatzmayr, G., Pricket, K., Troche, C., & Jiang, Z. 2009. Effect of aflatoxin culture on intestinal function and nutrient loss in laying hens. Poultry Science, 1235–1241. doi: 10.3382/ps.2008-00494
- Awad, W. A., Ghareeb, K., Abdel-Raheem, S., & Böhm, J. 2009. Effects of dietary inclusion of probiotic and synbiotic on growth performance, organ weights, and intestinal histomorphology of broiler chickens. Poultry Science, 88(1), 49–55. doi: 10.3382/ps.2008-00244
- Awad, W., Ghareeb, K., & Böhm, J. 2008. Intestinal structure and function of broiler chickens on diets supplemented with a synbiotic containing Enterococcus faecium and oligosaccharides. International Journal of Molecular Sciences, 9(11), 2205–2216. doi: 10.3390/ijms9112205
- Bhat, A. A., Uppada, S., Achkar, I. W., Hashem,
  S., Yadav, S. K., Shanmugakonar, M.,
  Al-Naemi, H. A., Haris, M., & Uddin, S.
  2019. Tight junction proteins and
  signaling pathways in cancer and

inflammation: A functional crosstalk. Frontiers in Physiology, 10(JAN), 1–19. doi: 10.3389/fphys.2018.01942

- Cabral, L. Q. T., Ximenez, J. A., Moreno, K. G. T., & Fernandes, R. 2020. Probiotics have minimal effects on appetite-related hormones in overweight or obese individuals: A systematic review of randomized controlled trials. Clinical Nutrition, 40(4), 1776–1787. doi: 10.1016/j.clnu.2020.10.028
- Cappucino, J. G. & Sherman, N. 2010. Microbiology: A laboratory manual (7th Ed.). Pearson Education, Inc., San Francisco, CA.
- Carvajal-Moreno, M. 2017. Do gastroenterologists consider aflatoxins as origin of digestive system cancers? Journal of Pharmacovigilance, 5(5). doi: 10.4172/2329-6887.1000242.
- Centers for Disease Control and Prevention. 2012. CDC - Health Studies Program: Chemical Exposures - Aflatoxin. Centers for Disease Control and Prevention. https://www.cdc.gov/nceh/hsb/chemical s/aflatoxin.htm
- Charan, J., & Kantharia, N. 2013. How to calculate sample size in animal studies? Journal of Pharmacology and Pharmacotherapeutics, 4(4), 303–306. doi: 10.4103/0976-500X.119726
- Cullen, J. M., Rueber, B. H., Hsieh, L. S., Hyde, D. M., & Hsieh, D. P. 1987. Carcinogenicity of Dietary Aflatoxin M1 in Male Fischer Rats Compared to Aflatoxin B1. Cancer Research, 47(7), 1913–1917.
- Dey, D. K., Chang, S. N., & Kang, S. C. 2021. The inflammation response and risk associated with aflatoxin B1 contamination was minimized by insect peptide CopA3 treatment and act towards the beneficial health outcomes. Environmental Pollution, 268, 115713. doi: 10.1016/j.envpol.2020.115713
- Ducatelle, R., Goossens, E., Meyer, F. De, Eeckhaut, V., Antonissen, G., Haesebrouck, F., & Immerseel, F. Van. 2018. Biomarkers for monitoring intestinal health in poultry: present status and future perspectives. Veterinary Research, 1–9. doi: 10.1186/s13567-018-0538-6
- El-Nezami, H., Mykkanen, H., Kankaanpaa, P., Salminen, S., & Ahokas, J. 2000. Ability

of Lactobacillus and Propionibacterium strains to remove aflatoxin B1 from the chicken duodenum. Journal of Food Protection, 63(4), 549–552. doi: 10.4315/0362-028x-63.4.549

- Feng, G. D., He, J., Ao, X., & Chen, D. W. 2017. Effects of maize naturally contaminated with aflatoxin B1 on growth performance, intestinal morphology, and digestive physiology in ducks. Poultry Science, 96(6), 1948–1955. doi: 10.3382/ps/pew420
- Firmin, S., Morgavi, D. P., Yiannikouris, A., & Boudra, H. 2011. Effectiveness of modified yeast cell wall extracts to reduce aflatoxin B1 absorption in dairy ewes. Journal of Dairy Science, 94(11), 5611–5619. doi: 10.3168/jds.2011-4446
- Food and Agricultural Organization of the United Nations and World Health Organization 2001. Health and nutritional properties of probiotics in food including powder milk with live lactic acid bacteria. World Health Organization.

http://www.who.int/foodsafety/publicati ons/fs\_manageme nt/en/probiotics.pdf

- Galarza-Aeeber, R., Latorre, J. D., Bielke, L. R., Kuttappan, V. A., & Tellez, G. 2016.
  Leaky gut and mycotoxins: aflatoxin B1 does not increase gut permeability in broiler chickens. Frontiers in Veterinary Science, 3(February), 1–8. doi: 10.3389/fvets.2016.00010
- Galosi, L., Desantis, S., Roncarati, A., Robino, P., Bellato, A., Nebbia, P., Ferrocino, I., Santamaria, N., Biagini, L., Filoni, L., Attili, A. R., & Rossi, G. 2021. Positive influence of a probiotic mixture on the intestinal morphology and microbiota of farmed guinea fowls (Numida meleagris). Frontiers in Veterinary Science, 8(October), 1–13. doi: 10.3389/fvets.2021.743899
- Gratz, S., Ta, M., Juvonen, R. O., Viluksela, M., Turner, P. C., & Mykka, H. 2006. Lactobacillus rhamnosus Strain GG modulates intestinal absorption, faecal excretion, and toxicity of aflatoxin B1 in rats. Applied and Environmental Microbiology, 72(11), 7398–7400. doi: 10.1128/AEM.01348-06
- He, L., Liu, Y., Guo, Y., Xiao, N., & Tan, Z. 2018. Influences of Aflatoxin B1 on main intestinal bacteria communities and

enzyme activities in mice. Toxin Reviews, 38(2), 121–126. doi: 10.1080/15569543.2018.1426611

- Hernandez-Mendoza, A., Garcia, H. S., & Steele, J. L. 2009. Screening of Lactobacillus casei strains for their ability to bind aflatoxin B1. Food and Chemical Toxicology, 47(6), 1064–1068. doi: 10.1016/j.fct.2009.01.042
- Huang, L., Duan, C., Zhao, Y., Gao, L., Niu, C., Xu, J. & Li, S. 2017. Reduction of aflatoxin B1 toxicity by Lactobacillus plantarum C88: A potential probiotic strain isolated from Chinese traditional fermented food "Tofu". PLoS ONE, 12(1), 1–16. doi: 10.1371/journal.pone.0170109
- Ibrahim., A. A. E. 2013. Vitamin A downregulation Bcl-2 and TGF-a expression during colon cancer in AFB1induced female rats. Journal of Natural Sciences Research, 3(5), 67-83.
- International Agency for Research on Canceer (IARC) 2002. Some traditional herbal medicines, some mycotoxins, naphthalene and styrene. IARC Monographs on the Evaluation of Carcinogenic Risks in Humans, 82: 1– 556. PMID:12687954.
- Jahanian, E., Mahdavi, A. H., Asgary, S., & Jahanian, R. 2016. Effect of dietary supplementation of mannanoligosaccharides on growth performance, ileal microbial counts, and morphology jejunal in broiler chicksexposed to aflatoxins. Livestock 190. 123-130. Science. doi: 10.1016/j.livsci.2016.05.008
- Jin, S., Yang, H., Jiao, Y., Pang, Q., Wang, Y., Wang, M., Shan, A., & Feng, X. 2021. Dietary curcumin alleviated acute ileum damage of ducks (Anas platyrhynchos) induced by AFB1 through regulating Nrf2-ARE and NF- κB signaling pathways. Foods, 10(6). doi: 10.3390/foods10061370
- Kazemi, A., Noorbala, A. A., & Djafarian, K. (2020). Effect of probiotic and prebiotic versus placebo on appetite in patients with major depressive disorder: post hoc analysis of a randomised clinical trial. Journal of Human Nutrition and Dietetics, 33(1), 56–65.
- Kumar, P., Mahato, D. K., Kamle, M., Mohanta, T. K., & Kang, S. G. 2017. Aflatoxins: A

global concern for food safety, human health and their management. Frontiers in Microbiology, 7(January), 1–10. doi: 10.3389/fmicb.2016.02170

- Lawrence, T. 2009. The Nuclear Factor NF-kB Pathway in Inflammation. Cold Spring Harbor Perspectives in Biology, 1(a001651), 1–10. doi: 10.1101/cshperspect.a001651
- Liew, W.-P.-P., & Mohd-Redzwan, S. 2018. Mycotoxin: Its Impact on Gut Health and Microbiota. Frontiers in Cellular and Infection Microbiology, 8(February). doi: 10.3389/fcimb.2018.00060
- Liew, W.-P.-P., Nurul-Adilah, Z., Than, L. T. L., & Mohd-Redzwan, S. 2018. The binding efficiency and interaction of Lactobacillus casei Shirota toward aflatoxin B1. Frontiers in Microbiology, 9(July), 1–12. doi: 10.3389/fmicb.2018.01503
- Liew, W.-P.-P., Sabran, M.-R., Than, L.-T.-L. & Abd-Ghani, F. 2022. Metagenomic and proteomic approaches in elucidating aflatoxin B1 detoxification mechanisms of probiotic Lactobacillus casei Shirota towards intestine. Food and Chemical Toxicology. 160. 112808. doi: 10.1016/j.fct.2022.112808
- Lye, M. S., Ghazali, A. A., Mohan, J., Alwin, N., and Nair, R. C. 1995. An outbreak of acute hepatic encephalopathy due to severe aflatoxicosis in Malaysia. American Journal of Tropical Medicine and Hygiene. 53, 68–72.
- Nikbakht Nasrabadi, E., Jamaluddin, R., Abdul Mutalib, M. S., Khaza'ai, H., Khalesi, S., & Mohd-Redzwan, S. 2013. Reduction of aflatoxin level in aflatoxin-induced rats by the activity of probiotic Lactobacillus casei strain Shirota. Journal of Applied Microbiology, 114(5), 1507–1515. doi: 10.1111/jam.12148
- Nurul-Adilah, Z., Liew, W.-P.-P., Mohd-Redzwan, S. & Amin, I. 2018. Effect of high protein diet and probiotic Lactobacillus casei Shirota supplementation in aflatoxin B1-induced rats. Biomed Research International, 23; 2018:9568351. doi: 10.1155/2018/9568351
- Oghenesuvwe, E. E., Ekene, N. E. & Ajaghaku, D. L. 2014. Guidelines on dosage calculation and stock solution preparation in experimental animals'

studies. Journal of Natural Science Research. 4(18).

- Pandey, I. & Chauhan, S. S. 2007. Studies on production performance and toxin residues in tissues and eggs of layer chickens fed on diets with various concentrations of aflatoxin AFB1. British Poultry Science. 48:6, 713-723. doi: 10.1080/00071660701713534
- Pandy, V. 2020. A Simple Method for Animal Dose Calculation in Preclinical Research. EC Pharmacology and Toxicology. 8. 1-2.
- Poloni, V., Magnoli, A., Fochesato, A., Cristofolini, A., Caverzan, M., Merkis, C. Montenegro, M., & Cavaglieri, L. 2019. A Saccharomyces cerevisiae RC016based feed additive reduces liver toxicity, residual aflatoxin B1 levels and positively influences intestinal morphology in broiler chickens fed chronic aflatoxin B1-contaminated diets. Animal Nutrition, 6(1), 31-38, doi: 10.1016/j.aninu.2019.11.006
- Rustemeyer, S. M., Lamberson, W. R., Ledoux, D. R., Rottinghaus, G. E., Shaw, D. P., Cockrum, R. R., Kessler, K. L., Austin, K. J. & Cammack, K. M. 2010. Effects of dietary aflatoxin on the health and performance of growing barrows. Journal of Animal Science. 88. 3624-30. doi: 10.2527/jas.2009-2663
- Schoultz, I., & Keita, Å. V. (2020). The intestinal barrier and current techniques for the assessment of gut permeability. Cells, 9(8), 1–30.
- Sobolewska, A., Bogucka, J., Dankowiakowska, A., Elminowska-Wenda, G., Stadnicka, K., & Bednarczyk, M. 2017. The impact of synbiotic administration through in ovo technology on the microstructure of a broiler chicken small intestine tissue on the 1st and 42nd day of rearing. Journal of Animal Science and Biotechnology, 8(1), 1–8. doi: 10.1186/s40104-017-0193-1
- Trebak, F., Alaoui, A., Alexandre, D., El, S., Anouar, Y., Chartrel, N., & Magoul, R. 2015. Neurotoxicology impact of aflatoxin B1 on hypothalamic neuropeptides regulating feeding behavior. Neurotoxicology, 49, 165–173. doi: 10.1016/j.neuro.2015.06.008
- Vdoviaková, K., Petrovová, E., Maloveská, M., Krešáková, L., Teleky, J., Elias, M. Z. J.,

& Petrášová, D. 2016. Surgical anatomy of the gastrointestinal tract and its vasculature in the laboratory rat. Gastroenterology Research and Practice, 2016 (Article ID 2632368). doi: 10.1155/2016/2632368

- Wang, F., Zuo, Z., Chen, K., Gao, C., & Yang,
  Z. 2018. Histopathological injuries, ultrastructural changes, and depressed
  TLR expression in the small intestine of broiler chickens with aflatoxin B1.
  Toxins, 10(131), 1–16. doi: 10.3390/toxins10040131
- Wang, L., Llorente, C., Hartmann, P., Yang, A., Chen, P. & Schnabl, B. 2015. Methods to determine intestinal permeability and bacterial translocation during liver disease. Journal of Immunological Methods, (421), 44–53. doi: 10.1016/j.jim.2014.12.015
- Wilson, F. D., Cummings, T. S., Barbosa, T. M., Williams, C. J., Gerard, P. D., & Peebles, E. D. 2018. Comparison of two methods for determination of intestinal villus to crypt ratios and documentation of early age-associated ratio changes in broiler chickens. Poultry Science, 97(5), 1757– 1761. doi: 10.3382/ps/pex349
- World Health Organization. 2018. Mycotoxins. World Health Organization. https://rb.gy/z9ldmw
- Yuki, N., Watanabe, K., Mike, A., Tagami, Y., Tanaka, R., Ohwaki, M., & Morotomi, M. 1999. Survival of a probiotic, Lactobacillus casei strain Shirota, in the gastrointestinal tract: Selective isolation from faeces and identification using monoclonal antibodies. International Journal of Food Microbiology, 48, 51–57. doi: 10.1016/s0168-1605(99)00029-x
- Zhang, S., Peng, X., Fang, J., Cui, H., Zuo, Z., & Chen, Z. 2014. Effects of aflatoxin B1 exposure and sodium selenite supplementation on the histology, cell proliferation, and cell cycle of jejunum in broilers. Biological Trace Element Research, 160(1), 32-40. doi: 10.1007/s12011-014-0009-5